

# Visual Corner

*Before*



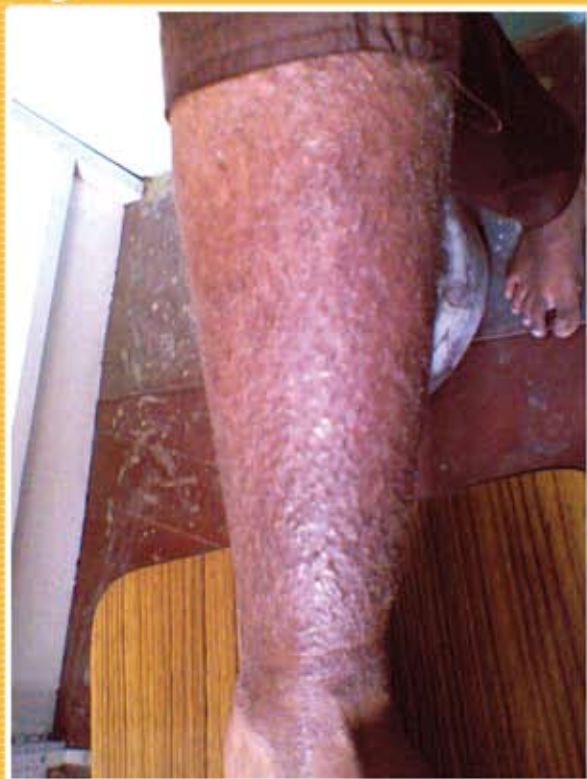

*Atopic dermatitis*

*After*



*...treated and contributed by Dr.D.Senthil Kumar,Panruti*

*Case history inside*