

Visual Corner

Verruca Vulgaris

Before



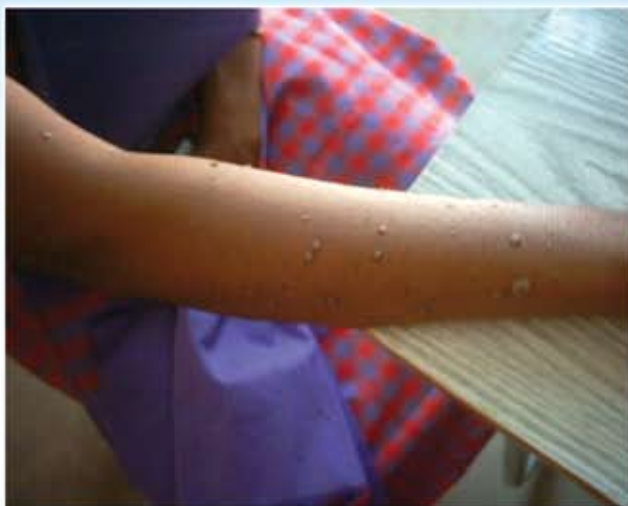

After



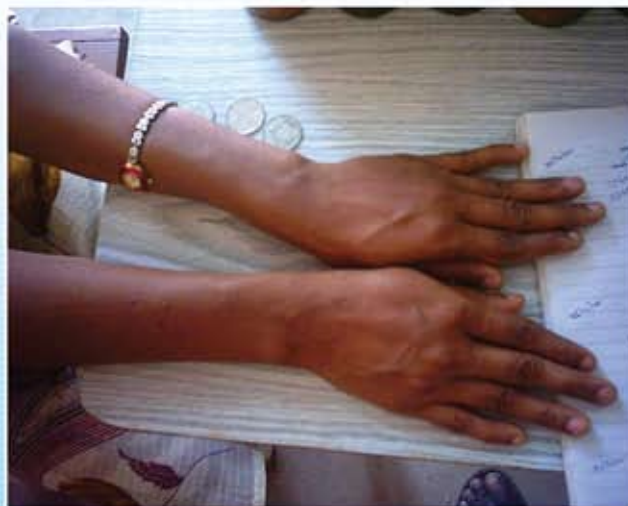

...treated and contributed by Dr S.Chidambaranathan M.D.(hom),Madurai

Case history inside